# A New 675 nm Laser Device in the Treatment of Facial Aging: A Prospective Observational Study

Giovanni Cannarozzo, MD,<sup>1</sup> Gilda Fazia, MD,<sup>2</sup> Luigi Bennardo, MD,<sup>2</sup> Federica Tamburi, MD,<sup>2</sup> Giuseppe Fabrizio Amoruso, MD,<sup>3</sup> Ester Del Duca, MD,<sup>2</sup> and Steven Paul Nisticò, MD, PhD<sup>2</sup>

## Abstract

**Objective:** To evaluate the effectiveness and safety of a 675 nm laser device in the treatment of facial aging. **Background:** Wrinkles represent a major sign of aging skin and are considered a major topic in cosmetic dermatology, representing a common problem that negatively impacts patients' quality of life. Different types of treatments are currently available. The aim of this study was to assess the efficacy and safety of a new 675 nm laser source system on facial wrinkles.

*Methods:* A total of 22 consecutive female (age  $49.36 \pm 8.72$ ) patients, with Fitzpatrick skin types II–IV and facial wrinkles, were treated with three sessions of a 675 nm laser system. Efficacy of treatment was assessed using the Modified Fitzpatrick Wrinkles Scale pre and postoperatively before 3 months.

**Results:** All 22 patients treated with the 675 nm laser had a significant improvement of facial wrinkles according to the FWS (from  $1.59\pm0.80$  to  $1\pm0.64$ ;  $p\leq0.001$ ). No side effects occurred except a mild ery-thematous rash in two patients.

*Conclusions:* This novel 675 nm laser system can be considered a promising and effective tool in patients with facial wrinkles, and it involves a simple post-treatment management.

Keywords: 675nm, laser, wrinkles, skin aging

## Introduction

**W**RINKLES ARE MAJOR clinical alterations of aging skin. The dermal layer of the skin contains well-organized and oriented collagen fibers that contribute to its firmness and smoothness. Cutaneous aging is a multifactorial process depending on both intrinsic factors (genetics, hormone, and metabolic), and extrinsic factors (long-term exposure to solar ultraviolet [UV], air pollution, smoking, poor nutrition, and chemicals).<sup>1</sup>

Intrinsic aging of skin is genetically determined, with different genes being involved. A genetic defect may lead to telomerase deficiency and thus to a blockade of cells in the basal layer replication, inducing the epidermis to become thinner. Intrinsic aging skin includes also an alteration of elastin, fibrillin, and oligosaccharides.<sup>2,3</sup>

An estrogen deficiency typical of menopause results in a rapid increase in skin aging. Hypoestrogenism causes a reduced production of hyaluronic acid with a consequent decrease in skin viscosity. The skin becomes tightened and thin, dry and wrinkled especially on the face, the seat of the greatest expression of hormonal receptors.<sup>4</sup>

Moreover, also the reactive oxygen species play a critical role in dermal extracellular matrix alterations of both intrinsic aging and photoaging.<sup>2</sup>

Exposure to UV radiation is the primary factor of extrinsic skin aging. The sun exposure mainly affects the stratum corneum, resulting in thickened skin due to reduced expression of collagen type VII in keratinocytes. Type VII collagen is the anchoring fibrils at the dermal– epidermal junction. This decrease contributes to wrinkles due to the weakened connection between dermis and epidermis, with an accumulation of abnormal elastic tissue deep in the dermis.<sup>5,6</sup>

Facial wrinkles may be classified into two types according to recent studies. Static wrinkles are always visible even

<sup>&</sup>lt;sup>1</sup>Department of Dermatology, University of Rome, Tor Vergata, Rome, Italy.

<sup>&</sup>lt;sup>2</sup>Department of Dermatology, Magna Graecia University, Catanzaro, Italy.

<sup>&</sup>lt;sup>3</sup>Unit of Dermatology, Mariano Santo Hospital, Cosenza, Italy.

Technical specifications	Available	Used in the protocol	
Wavelength	675 nm	675 nm	
Power	Up to 10 W	10 W	
Scan area size	$U_{\rm p}$ to $15 \times 15$ mm	$15 \times 15 \text{ mm}$	
Scanning shapes	Point, line, triangle, ellipse, hexagon, square	Square and ellipse	
Scan modes	Normal, Interlaced, SmartTrack	SmartTrack	
Dwell time	50–1000 ms	300–400 ms	
Spacing	0–4 mm	1–1.5 mm	
SmartStack	1–5	1	
Integrated skin cooler	Down to 5°C	5°C	

TABLE 1. DEVICE TECHNICAL SPECIFICATIONS

when all facial muscles are resting as they developed in thin stretched skin as a result of premature or natural aging processes. Dynamic wrinkles, on the contrary, appear temporarily after facial expression.

Degradation of collagen and abnormal elastin accumulation in the superficial dermis may cause loss of thickness and elasticity with formation of wrinkles.<sup>7</sup>

Treatment of facial wrinkles has become a major topic in cosmetic dermatology.

Development of nonsurgical procedures such as toxins, fillers, and chemical peels has restricted surgical indications and motivates patients to choose more easily these treatments.<sup>8</sup>

Treatment of facial wrinkles involves the use of different types of ablative and nonablative lasers. Ablative lasers target epidermal and dermal water, whereas nonablative lasers heat the epidermis, stimulating the fibroblast activity to produce new collagen. This treatment results in lower side effects and reduced downtime. However, this also means that more

ID	Sex	Age	Phototype	FWS before treatment	FWS after 3-month visit	Pain VAS	Side effect
1	F	42	2	1	0.5	0	None
2	F	47	4	1.5	1	1	None
3	F	63	2	3	2	3	None
4	F	51	3 3	3 2 2 3	1.5	0	None
5	F	59	3	2	1	2	None
6	F	68	2 2 3	3	2	3	None
7	F	54	2	1.5	0.5	1	None
8	F	41	3	1	1	0	None
9	F	45	2 3	0.5	0.5	1	None
10	F	56		2.5	1.5	2	None
11	F	42	2 2 3	1	0.5	1	None
12	F	59	2	2	1	2	None
13	F	45	3	1.5	1	1	None
14	F	49	4	2	1	3	Burns
15	F	53	2	2 2 3	1.5	2	None
16	F	58	3 2	3	2.5	1	None
17	F	36		0.5	0	0	None
18	F	38	4	1	0.5	3	Burns
19	F	43	3	0.5	0	0	None
20	F	38	3	1	0.5	1	None
21	F	46	2 4	1	1	2	None
22	F	53	4	1.5	1	0	None

TABLE 2	. PATIENTS'	<b>CHARACTERISTICS</b>

FWS, Fitzpatrick Wrinkles Scale; VAS, Visual Analog Scale.

clinical sessions may be required to achieve the desired results especially when treating deep lines or wrinkles.

Both  $CO_2$  and Er.YAG microablative laser systems and nonfractional nonablative systems in the near infrared (NIR) use water as a chromophore to transfer energy to collagen fibers. This step, although it has a proven efficacy, involves the entire dermal epidermal sector by introducing a more complex postoperative management.<sup>9</sup>

A new device emitting a red light at a wavelength of 675 nm has been evaluated. At this, the length waves show characteristically a high affinity with collagen fibers and minimal interaction with the vascular component. In this way, the device acts directly on the collagen.

The aim of the study was to investigate whether this new 675 nm fractional laser (RedTouch<sup>™</sup>; Deka Medical Lasers, Italy) induces remodeling of collagen, reducing the risks of side effects and simplifying post-treatment management in comparison with traditional ablative and nonablative lasers.<sup>10</sup>

#### **Materials and Methods**

The study included 22 consecutive female patients (median age  $49.36\pm8.72$  years), with Fitzpatrick skin types II–IV and facial wrinkles. These patients were treated in the Dermatology Department of University of Rome "Tor Vergata" and the Dermatological Unit of Magna Graecia University in Catanzaro, Italy. Patients were treated with three sessions of the RedTouch laser with standard settings (power: 10 W, dwell time: 300–400 ms, spacing: 1–1.5 mm, cooling: 5°C) (Table 1).

The system includes a  $15 \times 15$  mm scanning system capable of generating ablative microzones and selective thermal damage on treated areas preserving the epidermal layer from heat damage thanks to a 5°C integrated skin cooling system.

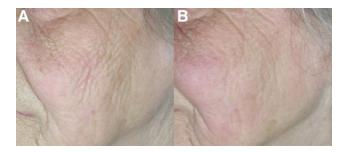

**FIG. 1.** (A) Before treatment and (B) 3-month follow-up (patient no. 6).

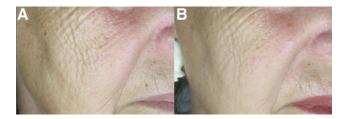

**FIG. 2.** (A) Before treatment and (B) 3-month follow-up (patient no. 10).

A transparent conductive gel was used in all procedures (Ultrasound transmission Gel G007 Eco by Fiab https://www.fiab.it/prodotti\_eng.php?a=gel&t=1&e=0&i=5).

Exclusion criteria for the study were the following: hypersensitivity to light in the NIR wavelength region; use of photosensitive medications; use of anticoagulant and/or immunosuppressant drugs. Patients with seizure disorders triggered by light, pregnant patients, patients with personal or family history of skin cancer, and patients who have been exposed to the sun for several hours in 3 weeks before treatment (for any skin type) were excluded; also, tattoos or skin disorders on the treated areas were contraindicated to treatment.

Sessions were performed with a 30-day interval.

Treatment was carried out by passing the handpiece in contact with the skin surface, without excessive pressure, with consecutive spots and no overlapping on affected areas. Two laser passes were performed. Areas close to the bone surface (forehead, cheekbone, *etc.*) were treated with only one passage to avoid minor burns and/or hyperpigmentation. Application of topical anesthetics was optional: it was used in only three patients and completely removed before treatment. After treatment, skin was cooled with cold watersoaked gauzes and a nonsteroidal anti-inflammatory cream was applied.<sup>11</sup> Postoperative recommendations included the use of total block mineral sunscreens for the whole treatment and follow-up period.

The efficacy and safety of the study were assessed using three methods:

- (1) Comparison of digital photographs before and 3 months after the last treatment.
- (2) Modified Fitzpatrick Wrinkles Scale (FWS) assessed by investigator compared with baseline<sup>12</sup> (0—no wrinkles, continuous skin line; 0, 5—very shallow yet

visible wrinkle; 1—fine wrinkle; 1, 5—visible wrinkle up to 1 mm in depth; 2—visible wrinkle from 1 to 2 mm in depth; 2, 5—wrinkle 2 to 3 mm in depth; 3—deep wrinkle >3 mm in depth).

 (3) Visual Analog Scale (VAS) of 5 points (0—none, 1—slight pain, 2, 3—moderate pain, 4—severe pain, 5—intolerable pain) to evaluate safety and tolerance.

The appearance of side effects such as blistering, scarring, burns, hypopigmentation, or hyperpigmentation has also been monitored. Statistical analysis was performed using paired Student's T test. Informed consent regarding the possible risks of the procedures and the use of photographs for scientific reasons were obtained. This study was approved by the Ethics Committee Calabria Centro with reference number 373/2019. Patient's characteristics are reported in Table 2.

## Results

Nineteen out of 22 patients treated with the RedTouch laser had significant improvement of facial wrinkles according to FWS and photographic evaluation. The scores decreased significantly from baseline  $(1.59\pm0.80)$  to 3 months of follow-up  $(1\pm0.64)$  after the last treatment  $(p \le 0.001)$  (Figs. 1–4). Pain, measured using VAS, was minimum (Pain VAS:  $1.32\pm1.09$ ) for the majority of subjects, with good patient satisfaction. The only side effect, occurred in two patients, consisted of minor burns.

## Discussion

Treatment of facial wrinkles has become a major issue in cosmetic dermatology. Superficial wrinkles are associated with textural changes of the skin surface caused by intrinsic and extrinsic changes with abnormalities in the metabolism of collagen and elastic fibers.<sup>13</sup> Ablative lasers vaporize tissue and therefore are more aggressive when compared with nonablative lasers. The potential damaging risks associated with nonablative lasers are significantly lower when compared with ablative ones.<sup>14</sup> The major benefit for these devices is their significant reduction in postoperative downtime when compared with CO<sub>2</sub>/erbium lasers.<sup>10</sup> Patients experience as little as a few hours of erythema without other side effects such as scaling or peeling of the skin. Nonablative lasers offer different targeted treatments focused on textural improvements, acne treatment, and overall skin aging. These devices may also be used in patients with

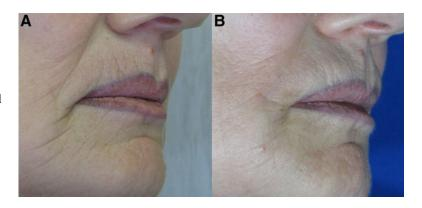

**FIG. 3.** (A) Before treatment and (B) 3-month follow-up (patient no. 15).

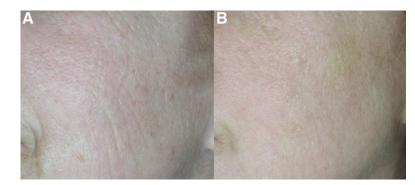

**FIG. 4.** (A) Before treatment and (B) 3-month follow-up (patient no. 2).

darker skin types because, unlike ablative lasers, they do not induce hyperpigmentation. The system used in this study emits a 675 nm wavelength red light through a  $15 \times 15$  mm scanning system. In addition to power and pulse duration, the distance between microthermal zones has been added as a third operating parameter.

The depth reached at each emission has been calculated at 400 microns. Therefore, a thermal column is formed; this thermal column conducts heat to the surrounding areas causing immediate collagen shrinkage and denaturation with subsequent new collagen formation and consequent wrinkle "smoothing."

The system used in this study allows different possible combinations of the abovementioned operating parameters to treat different signs of skin aging. The device is also equipped with a 5°C skin contact cooling handpiece to preserve the epidermis from damage caused by the increase in temperature.

Its wavelength has high affinity for collagen fibers, and therefore, in our opinion, it represents a promising treatment strategy for wrinkles, without interaction with the vascular component of the dermis; therefore, risk of side effects and post-treatment management are minimized.

Fractional microablative rejuvenation, another potential treatment for skin aging, acts by producing areas of thermal damage with ablative and coagulation components due to the interaction of the  $CO_2$  or Er:YAG laser with the water chromophore. The great benefit brought about by cell renewal entails the formation of fibrin microcrusts with careful postoperative management.<sup>15</sup> On the contrary, fractional nonablative rejuvenation systems use NIR sources that interact with water to generate coagulation columns with the formation of microscopic epidermal necrotic debris (MENDs) or dermoepidermal detachment typical of the postoperative course of NIR systems.<sup>10</sup>

Both  $CO_2$  and Er:YAG microablative laser systems and nonfractional nonablative systems in the NIR use water as a chromophore to transfer energy to collagen fibers and involve the entire dermal epidermal sector by introducing a more complex postoperative management.<sup>9</sup>

This new 675 nm wavelength device, according to its spectral absorbance, acts directly on the collagen component: heat is directly transferred to collagen fibers without targeting other chromophores.<sup>16</sup>

The energy delivered to collagen induces collagen regeneration, hence promoting the production of dermal collagen and the straightening of elastic fibers. This new laser device has been proposed also in the treatment of other lesions rich in collagen, such as acne scars,<sup>17</sup> with very promising results. Thanks to its high affinity for melanin, this device has been also proposed in the treatment of hyperpigmentations.<sup>18</sup> Treatment is easy to perform, and not very painful thanks to the preventive skin cooling. The laser used creates 1-mm-wide thermal zones with no damage of the epidermal layers thanks to the contact cooling system. No formation of MENDs or dermoepidermal detachment has been observed unlike the postoperative course of fractional systems with an NIR emission with smaller spot sizes (100–300 micron). Absence of crusts and/or microcrusts in the postoperative time gives a minimal impact on the relational life of the patients. The RedTouch laser ability to act on collagen fibers makes this device promising for the treatment of chronoaging and pigmented disorders.

Limitations of the study include the small number of patients without a control group. Further, evaluation by means of the Fitzpatrick Wrinkles and Elastosis Scale (FWS) and photographs to determine the clinical severity of facial wrinkles were performed using investigator evaluation.

#### Conclusions

In conclusion, the results of this study show that the 675 nm laser source system used in this study may be considered an effective and safe tool to treat signs of skin aging such as wrinkles. Further, it is associated with a low risk of side effects and a simple post-treatment management.

### Acknowledgment

Special thanks to Mr. Tiziano Zingoni for his contribution to the work.

#### Author Disclosure Statement

No competing financial interests exist.

#### **Funding Information**

No funding was received.

#### References

- 1. Kazanci A, Kurus M, Atasever A. Analyses of changes on skin by aging. Skin Res Technol 2017;23:48–60.
- Sorg O, Kaya G. Vieillissement cutané. In: Dermatologie et infections sexuellement transmissibles. JH Saurat, JM Lachapelle, D Lipsker, L Thomas (eds). Paris: Elsevier Masson, 2009; pp. 931–940.

- Naylor EC, Watson RE, Sherrat MJ. Molecular aspects of skin ageing. Maturitas 2011;69:249–256.
- Blume-Peytavi U, Atkin S, Gieler U. Skin academy: hair, skin, hormones and menopause—current status/knowledge on the management of hair disorders in menopausal women. Eur J Dermatol 2012;22:310–318.
- Makrantonaki E, Zouboulis CC. Molecular mechanisms of skin aging: state of the art. Ann N Y Acad Sci 2007;1119: 40–50.
- Contet-Audonneau JL, Jeanmaire C, Pauly G. A histological study of human wrinkle structures: comparison between sun-exposed areas of the face, with or without wrinkles, and sun-protected areas. Br J Dermatol 1999; 140:1038–1047.
- 7. Fujimura T, Hotta M. The preliminary study of the relationship between facial movements and wrinkle formation. Skin Res Technol 2012;18:219–224.
- Landau M. Combination of chemical peelings with botulinum toxin injections and dermal fillers. J Cosmet Dermatol 2006;5:121–126.
- 9. Mercuri S, Brianti P, Cestone E, Dattola A, Nisticò SP. Effective use of nonablative fractional laser on multiple whip scars. Photomed Laser Surg 2018;36:337–339.
- Cannarozzo G, Nisticò SP, Nouri K, Sannino M. Nonablative lasers and fractional nonablative lasers (near and middle infrared): organ tissue. In: Atlas of Lasers and Lights in Dermatology. Cham: Springer-Nature, 2020.
- 11. Nistico SP, Del Duca E, Tamburi F, et al. Superiority of a vitamin B12-barrier cream compared with standard glycerol-petrolatum-based emollient cream in the treatment of atopic dermatitis: a randomized, left-to-right comparative trial. Dermatol Ther 2017;30:5.
- Shoshani D, Markovitz E, Monstrey SJ, Narins DJ. The modified Fitzpatrick Wrinkle Scale: a clinical validated measurement tool for nasolabial wrinkle severity assessment. Dermatol Surg 2008;34 Suppl 1:S85–S91; discussion S91.

- Varani J, Spearman D, Perone P, et al. Inhibition of type I procollagen synthesis by damaged collagen in photoaged skin and by collagenase-degraded collagen in vitro. Am J Pathol 2001;158:931–942.
- Ciocon DH, Doshi D, Goldberg DJ. Non-ablative lasers. Curr Probl Dermatol 2011;42:48–55.
- 15. Mercuri SR, Brianti P, Dattola A, et al. CO2 laser and photodynamic therapy: study of efficacy in periocular BCC. Dermatol Ther 2018;31:e12616.
- Scholkmann F, Kleiser S, Metz AJ, et al. A review on continuous wave functional near-infrared spectroscopy and imaging instrumentation and methodology. Neuroimage 2014;85 Pt 1:6–27.
- 17. Cannarozzo G, Silvestri M, Tamburi F, et al. A new 675-nm laser device in the treatment of acne scars: an observational study. Lasers Med Sci 2020. DOI: 10.1007/s10103-020-03063-6.
- Nisticò SP, Tolone M, Zingoni T, et al. A new 675 nm Laser Device in the treatment of melasma: results of a prospective observational study. Photomed Photobiomodul Laser Surg 2020;38:560–564.

Address correspondence to: Luigi Bennardo, MD Department of Health Sciences Magna Graecia University Viale Europa SNC Catanzaro 88100 Italy

E-mail: luigibennardo10@gmail.com

Received: June 4, 2020. Accepted after revision: June 29, 2020. Published online: January 14, 2021.